

Campylobacter bacteremia: A case report

Harshal Parikh^{1*}, Anurag Shrimal², Gaurav Gupta³

¹Consultant Microbiologist, ^{2,3}Consultant Abdominal, Organ Transplant HPB Surgery, ¹Dept. of Microbiology, Wockhardt Hospitals Limited, Mumbai, Maharashtra, India

Abstract

Campylobacter bacteremia is rarely encountered, probably due to the fastidious nature of the organism. Moreover, it could be transient in nature, especially in immunocompetent individuals, but life-threatening in immunocompromised patients. We report a case of probable transient bacteremia in a recently diagnosed case Cirrhosis of Liver due to Autoimmune hepatitis with Primary Sclerosing Cholangitis.

Keywords: Campylobacter, Bacteremia, Immunocompromised.

Introduction

Campylobacter, a fastidious bacterium, remains an uncommon cause of bloodstream infection.¹ The incidence of campylobacteremia varies between 0.1% and 0.4% of the total incidence of Campylobacter infections.² At least 10 different *Campylobacter* species have been documented in bacteremia cases; but predominantly it is associated with *C. jejuni*, *C. coli*, and *C. fetus* infections.³ *Campylobacter* bacteremia occurs mainly in immunocompromised patients.¹ Presenting one such case of *C. jejuni* bacteremia.

Case Report

A 52 year old woman presented with high grade fever with chills, nausea and decreased appetite. She was recently diagnosed as a case of Cirrhosis of Liver due to autoimmune hepatitis (Antinuclear antibodies positive; Anti-smooth muscle antibody negative) with Primary Sclerosing Cholangitis. She received immunosuppressant therapy with azathioprine for about a couple of months and later switched to steroids, causing steroid-induced diabetes mellitus. She was admitted with similar complaints to another hospital a month back where her blood culture grew *Klebsiella pneumoniae*. On examination the patient had bilateral oedema, icterus, temperature was 37⁰C, heart rate was 86 beats/minute, blood pressure was 100/56 mm of Hg. Complete blood count revealed haemoglobin of 10.3 g/dl, total leucocyte count of cells/mm³ and platelet count of 73,000/mm³.³ Biochemistry work-up showed AST of 22 U/L, ALT of 72 U/L, total bilirubin of 10.9 mg/dl (direct 7.7 mg/dl), CA-125 of 321 U/ml. Urine and two sets (comprising an aerobic and anaerobic bottle) of blood cultures were drawn and patient was put on artesunate, piperacillin-tazobactam, teicoplanin and fluconazole. Malaria antigen was not detected. Her CMV IgG was reactive. Urine culture had no growth. Ultrasound of the abdomen revealed minimal ascitis.

Blood culture was performed using an automated system (BacT/Alert; bioMérieux, France;) using BacT/Alert

plus culture media bottles. Aerobic bottles turned positive after 72 hours which revealed Gram negative spiral bacilli of various size (2 - > 20 spirals).



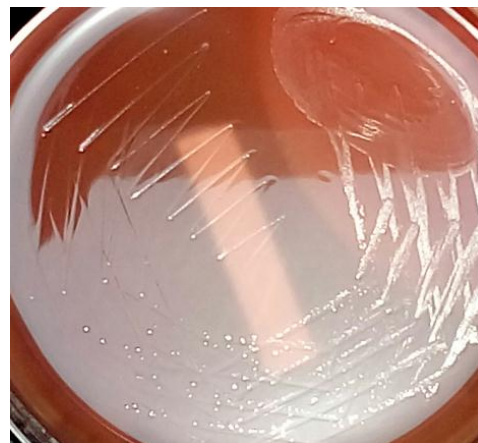

Fig. 1: Campylobacter agar plate



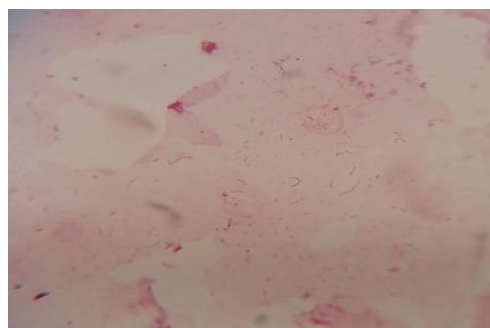

Fig. 2: Gram Stain 100X

Subcultures were performed on common bacteriological culture media (5% sheep blood agar, chocolate agar and MacConkey agar) but no microorganism growth on the plate culture was seen after 48 hours of incubation at 35°C. The clinician was alerted about the possibility of microaerophilic organism (*Helicobacter*,

*Corresponding Author: Harshal Parikh, Dept. of Microbiology, Wockhardt Hospitals Limited, Mumbai, Maharashtra, India
Email: harshalparikh@yahoo.co.in
<http://doi.org/10.18231/j.ijmmttd.2019.039>

Campylobacter or Arcobacter species). Since the patient had no further fever spikes and the bacterial identification was awaited she was continued on piperacillin-tazobactam and rest of the antibiotics were stopped. Patient was discharged after 7 days. One of the bottle was sent to our reference laboratory. The organism was kept viable by subculturing into another bottle. Simultaneously, it was subcultured on Campylobacter agar plate (HiMedia) and incubated at 42^oC for 72 hours under anaerobic and microaerophilic conditions. The colonies were tiny, translucent, convex, entire and glistening, which were oxidase and catalase positive.

Meanwhile the reference laboratory identified the isolate as Campylobacter jejuni by MALDI-TOF (Metropolis Mumbai) only after 7 days. However, antimicrobial susceptibility testing could not be done due to the fastidious nature of the organism.

Discussion

One of the most common extraintestinal manifestations of Campylobacter species is bacteremia.³ Campylobacter jejuni is one of the main bacterial cause of enteroinvasive diarrhea. As compared with Salmonella infections, infections caused by C. jejuni are only rarely complicated by extra intestinal localization or bacteremia.¹ A pubmed search revealed most of these bacteremias are reported from developed countries,¹⁻³ while there are a few reports from the developing countries.⁴ Similarly, in India bacteremia due to Campylobacter was reported by Waghmare A. et al following scaling and root planing.⁵ However, this is the first report from India with an underlying liver disease. Since blood cultures are not routinely performed for patients with acute gastrointestinal illnesses⁴ and the absence of specific Campylobacter isolation protocols, and the unknown sensitivity of the automated systems for the detection of Campylobacter spp., may be resulting in an underestimation of Campylobacter-related bacteremia.^{4,6} In a large percentage of cases the clinical presentation of Campylobacter bacteraemia may show a febrile illness without gastrointestinal symptoms,⁷ which was also the case in our patient. C. jejuni bacteremia can be transient in immunocompetent patients¹ and this can resolve without antimicrobial therapy. Conversely, individuals with immune deficiency or another serious underlying condition (cardiovascular disorders, hematological malignancies, liver disease, human immunodeficiency virus infection and hypogammaglobulinemia) are exposed to an increased risk of bacteremia due to C. jejuni. In these individuals, an effective antimicrobial treatment has been significantly associated with an improved outcome.⁷ A lack of specific

clinical findings of Campylobacter bacteremia¹ and absence of consensus on optimal antibiotic regimen makes it difficult for the clinician to select an appropriate antimicrobial therapy.⁷ Our patient was treated with piperacillin-tazobactam for 14 days with no untoward consequences. However, Campylobacter isolates are not regularly susceptible to penicillins [22–24] and the β -lactamase enzyme found in C. jejuni is preferentially inhibited by clavulanic acid, but not by tazobactam or sulbactam.⁷ Due to the fastidious nature of the organism antimicrobial susceptibility could not be performed. Since the patient did not relapse, it could have been a transient bacteremia which got resolved on its own.

Thus to conclude Campylobacter bacteremia should be considered in immunocompromised patients especially when the organism doesn't grow under routine aerobic conditions and appropriate antimicrobial therapy should be started.

Source of Funding

None.

Conflict of Interest

None.

References

1. Pacanowski J. Campylobacter Bacteremia: Clinical Features and Factors Associated with Fatal Outcome. *Clin Infect Dis* 2008;47:790-6.
2. Harvala H. Increased number of Campylobacter bacteraemia cases in Sweden, 2014. *Clin Microbiol Inf* 2016. <http://dx.doi.org/10.1016/j.cmi.2015.11.013>.
3. Kaakoush N. Global epidemiology of Campylobacter infection. *Clin Microbiol Rev* 2015;28(3):687-720.
4. Anvarinejad M. Campylobacter jejuni Bacteremia in a Patient With Acute Lymphocytic Leukemia. *Iran Red Crescent Med J* 2016;18(6):e23992.
5. Waghmare AS, Vhanmane PB, SavithaB, Chawla RL, Bagde HS. Bacteremia following scaling and root planing: A clinico-microbiological study. *J Indian Soc Periodontol* 2013;17:725-30.
6. Louwen R, Baarlen P, Vliet AH, Belkum A, Hays JP, Endtz HP et al. Campylobacter bacteremia: a rare and under-reported event? *Eur J Microbiol Immunol* 2012;2:76–87. <http://dx.doi.org/10.1556/EuJMI.2.2012.1.11>.
7. Gallo MT, et al. Campylobacter jejuni Fatal Sepsis in a Patient with Non-Hodgkin's Lymphoma: Case Report and Literature Review of a Difficult Diagnosis. *Int. J Mol Sci* 2016;17(4):544; doi:10.3390/ijms17040544.

How to cite this article: Parikh H, Shrimal A, Gupta G. Campylobacter bacteremia: A case report. *Int J Med Microbiol Trop Dis* 2019;5(3):174-5.